

# A PATIENT WITH A 19-MONTH DURATION VLU WITH A HISTORY OF RECURRENCE HEALED FOLLOWING TREATMENT WITH ACCEL-HEAL

Anecdotal reports have suggested that wounds healed after treatment with Accel-Heal may have more durable repair. In this case study, a patient with a venous leg ulcer (VLU) with a history of repeated breakdown, was treated with Accel-Heal.

## Patient and wound:



- 69-year old male, security worker with long periods spent standing
- Hypertension, hyperlipidaemia, eczema
- Past, multiple surgeries for incompetent veins



- VLU which had previously recurred despite compliance with 4-layer compression
- 19 month duration

Treated with Accel-Heal underneath the compression bandaging



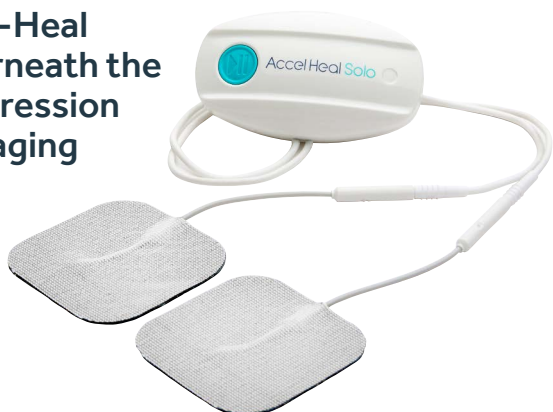

The aim of this case report was to evaluate the response of a hard-to-heal ulcer to Accel-Heal

## Wound bed improved within 5-days:



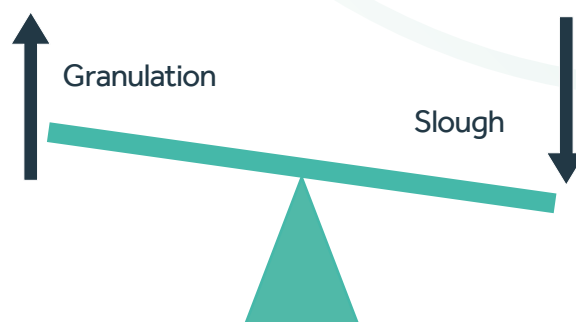

## Reduced wound size:

Complete healing was achieved



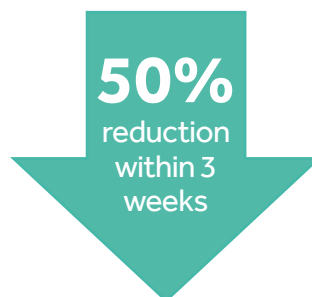

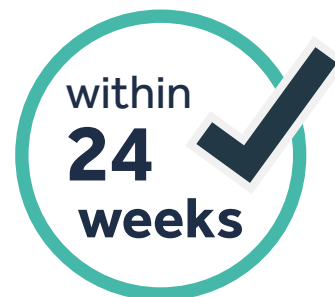

## Skin condition improved:

Excema reduced with fewer flares

**Conclusion and interpretation:** The quick turnaround in clinical signs towards healing suggested that Accel-Heal was responsible for changing the physiology of the wound towards healing. Accel-Heal was used easily along-side gold standard care, compression bandaging.

[VIEW ACCEL HEAL PRODUCT INFO>](#)